

Flexor Tendon Repair Postoperative Rehabilitation: The Saint John Protocol

Amanda Higgins, BSc (OT)*; Donald H. Lalonde, MD, FRCSC†

he wide awake approach to flexor tendon repairs has decreased our rupture rate by 7% by allowing us to identify and repair tendon gaps during the surgery before we close the skin. Eliminating any gap with full fist flexion and extension testing during the surgery gives us the confidence to move away from full fist place and hold to true active movement as advocated by Tang.^{2,3} If a patient gets a good 4 to 6 strand repair that does not gap when tested during surgery, we believe that full fist place and hold should be abandoned in favor of true active movement even when patients are sedated during surgery and do not get the benefits of wide awake flexor tendon repair.^{4,5} (See video, Supplemental Digital Content 1, which outlines the 5 reasons we have moved toward up to half a fist of true active protected finger flexion and away from full fist place and hold for zone 2 flexor tendon injuries. This video is available in the "Related Videos" section of the Full-Text article on PRSGlobalOpen.com or available at http://links.lww.com/PRSGO/A292.)

First 3 to 5 days after surgery. (See video, Supplemental Digital Content 2, which outlines The Saint John rehabilitation Protocol for the first 2 weeks after flexor tendon repair with 3 to 5 days of immobilization and elevation followed by passive warm ups and up to half a fist of early protected true active finger flexion. This video is available in the "Related Videos" section of the Full-Text article on PRSGlobalOpen. com or available at http://links.lww.com/PRSGO/A293.)

 Patients are taught during wide awake flexor tendon repair surgery to not move their fingers at all and to keep the hand elevated at all times in these early postoperative days to avoid bleeding in the wound. Internal bleeding causes clot, and clot becomes scar. Waiting 3 to 5 days before moving lets the swelling, work of flexion, and friction decrease to minimize the risk of rupture. Collagen formation does not start until day 3, so detrimental immediate movement is not necessary.

From the *Occupational Therapy Department, Saint John Regional Hospital, Saint John, New Brunswick and †Dalhousie University, Saint John, Canada.

Copyright © 2016 The Authors. Published by Wolters Kluwer Health, Inc. on behalf of The American Society of Plastic Surgeons. All rights reserved. This is an open-access article distributed under the terms of the Creative Commons Attribution-Non Commercial-No Derivatives License 4.0 (CCBY-NC-ND), where it is permissible to download and share the work provided it is properly cited. The work cannot be changed in any way or used commercially without permission from the journal.

Plast Reconstr Surg Glob Open 2016;4:e1134; doi: 10.1097/GOX.000000000001134; Published online 23 November 2016.

We no longer do full fist "place and hold!"
What we see is full fist "buckle and jerk"

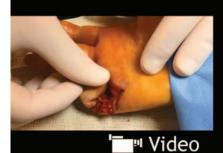

WALANT has taught us to avoid full fist flexion in therapy after surgery (allow up to half a fist)

Video Graphic 1.

Why we do true active movement instead of full fist place and hold? See video, Supplemental Digital Content 1, which outlines the 5 reasons we have moved toward up to half a fist of true active protected finger flexion and away from full fist place and hold for zone 2 flexor tendon injuries. This video is available in the "Related Videos" section of the Full-Text article on PRSGlobalOpen.com or available at http://links.lww.com/PRSGO/A292.

• Immediately after surgery, our awake patients are immobilized in a dorsal block splint with wrist up to 45 degrees of extension and hand in a comfortable position, metacarpal phalangeal joint joints in 30 degrees of flexion and IP joints in full extension.

Four days to 2 weeks (10 repetitions every waking hour).

- "You can move it but you can't use it!" is the key important hand and finger movement rule emphasized to patients at least 3 times during the flexor repair surgery and at each visit.
- Edema control through elevation of hand and gentle finger compression wrap (Coban, 3M, Hartford City, Ind. or Co-Flex, Andover Healthcare Inc., Salisbury, Mass.).
- Within dorsal blocking splint involving the wrist, patients are taught passive flexion of all digits as a "warm up" before active flexion.
- Active IP joint extension with MP joint blocked in flexion to prevent interphalangeal joint flexion contractures.

Disclosure: The authors have no financial interest to declare in relation to the content of this article. The Article Processing Charge was waived at the discretion of the Editor-in-Chief.

Supplemental digital content is available for this article. Clickable URL citations appear in the text.

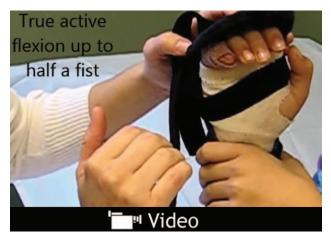

Video Graphic 2.

First 2 weeks after flexor zone 2 tendon repair. See video, Supplemental Digital Content 2, which outlines The Saint John rehabilitation Protocol for the first 2 weeks after flexor tendon repair with 3 to 5 days of immobilization and elevation followed by passive warm ups and up to half a fist of early protected true active finger flexion. This video is available in the "Related Videos" section of the Full-Text article on PRSGlobalOpen.com or available at http://links.lww.com/PRSGO/A293.

- True active flexion up to one third to half of a fist; initiating movement at the distal interphalangeal joint (active hook fist).
- No tension, painful or forceful movement. We encourage our patients to be off all pain medicine and follow pain guided hand therapy before starting true active movement.

Two to 4 weeks. (See video, Supplemental Digital Content 3, which outlines The Saint John rehabilitation Protocol in the 2 to 4 weeks after flexor tendon repair with progressive flexion, short Manchester splinting, and synergistic motion. This video is available in the "Related Videos" section of the Full-Text article on PRSGlobalOpen. com or available at http://links.kww.com/PRSGO/A294.)

- Dorsal block splint is shortened to Manchester short splint.⁴
- Active synergistic exercise program in the Manchester short splint.
- Patients work toward half to full active fist position and up to 45 degrees of wrist extension.
- Continue full IP joint extension with MP in full flexion.
- Work toward achieving full fist position by 6 weeks.

Six weeks. (**See video**, **Supplemental Digital Content 4**, which outlines The Saint John rehabilitation Protocol for the remaining 4 to 8 weeks after flexor tendon repair. This video is available in the "Related Videos" section of the Full-Text article on PRSGlobalOpen.com or available at http://links.lww.com/PRSGO/A295.)

- Manchester short splint discontinued.
- Patients can start to use the hand for light activity.
- Start palm-based or digit extension splints at night if needed to correct IPJ flexion contractures. Relative motion flexion orthoses during daytime activity are also helpful.

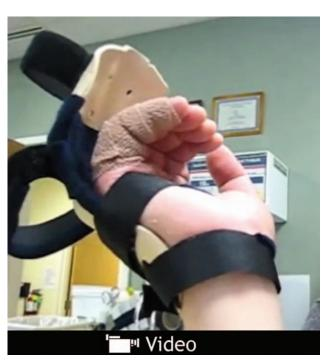

Video Graphic 3.

Two to 4 weeks after flexor zone 2 tendon repair. See video, Supplemental Digital Content 3, which outlines The Saint John rehabilitation Protocol in the 2 to 4 weeks after flexor tendon repair with progressive flexion, short Manchester splinting, and synergistic motion. This video is available in the "Related Videos" section of the Full-Text article on PRSGlobalOpen.com or available at http://links.lww.com/PRSGO/A294.



Video Graphic 4.

Four to 8 weeks after flexor zone 2 tendon repair. See video, Supplemental Digital Content 4, which outlines The Saint John rehabilitation Protocol for the remaining 4 to 8 weeks after flexor tendon repair. This video is available in the "Related Videos" section of the Full-Text article on PRSGlobalOpen.com or available at http://links.lww.com/PRSGO/A295.

Don Lalonde, MD, FRCSC
Dalhousie University
Suite C204, 600 Main Street
Saint John, NB E2K 1J5 Canada
E-mail: dlalonde@drlalonde.ca

REFERENCES

 Higgins A, Lalonde DH, Bell M, et al. Avoiding flexor tendon repair rupture with intraoperative total active movement examination. *Plast Reconstr Surg.* 2010;126:941–945.

- Tang JB. Indications, methods, postoperative motion and outcome evaluation of primary flexor tendon repairs in Zone 2. J Hand Surg Eur Vol. 2007;32:118–129.
- 3. Bo Tang J, Xing SG, McGrouther D, et al. Flexor tendon repair of the finger. In: Lalonde DH, ed. *Wide Awake Hand Surgery*, Chapter 32. Boca Raton, FL: Taylor & Francis Group; 2016.
- 4. Howell JW, Peck F. Rehabilitation of flexor and extensor tendon injuries in the hand: current updates. *Injury*. 2013;44:397–402.
- Wong JK, Peck F. Improving results of flexor tendon repair and rehabilitation. *Plast Reconstr Surg.* 2014;134:913e–925e.